EXAMPLE
SIMPLE TRANSVERSE ADOLESCENT



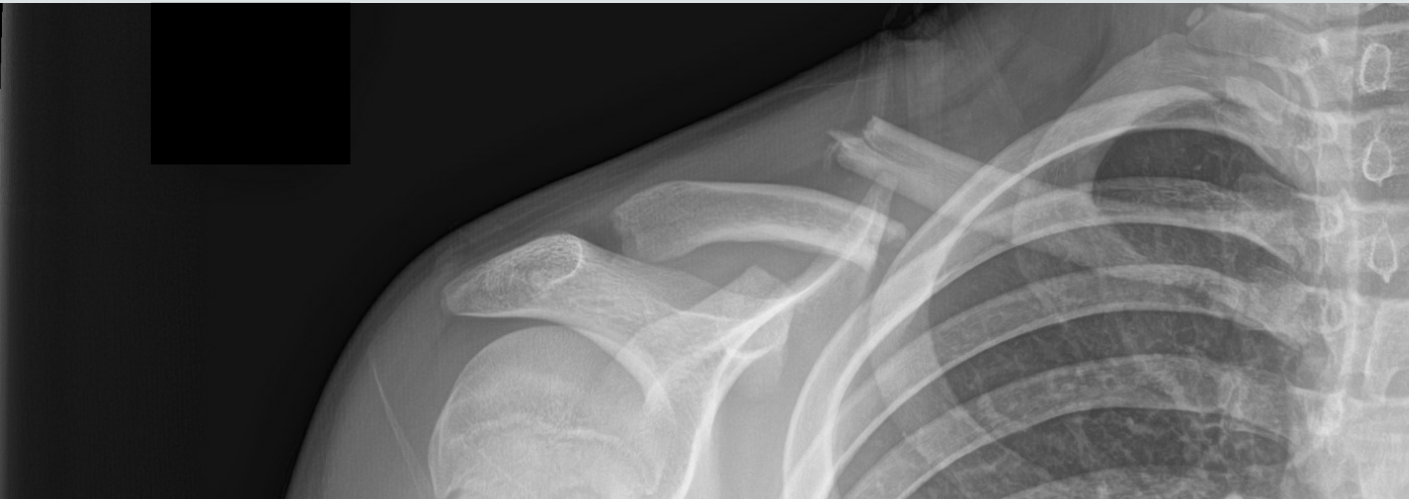

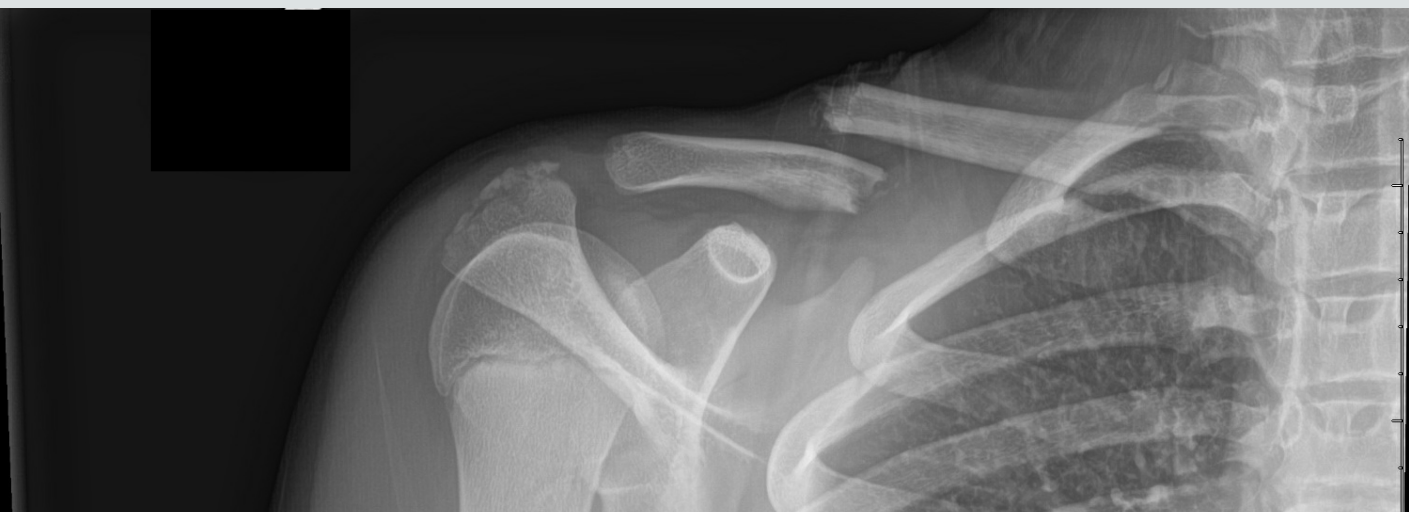

EXAMPLE SIMPLE TRANSVERSE ADOLESCENT



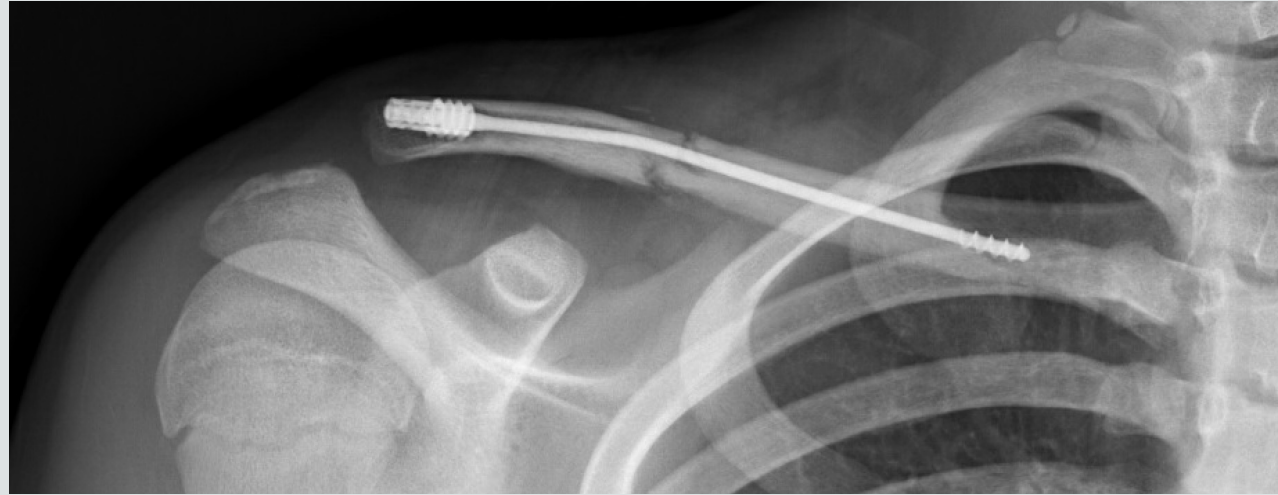

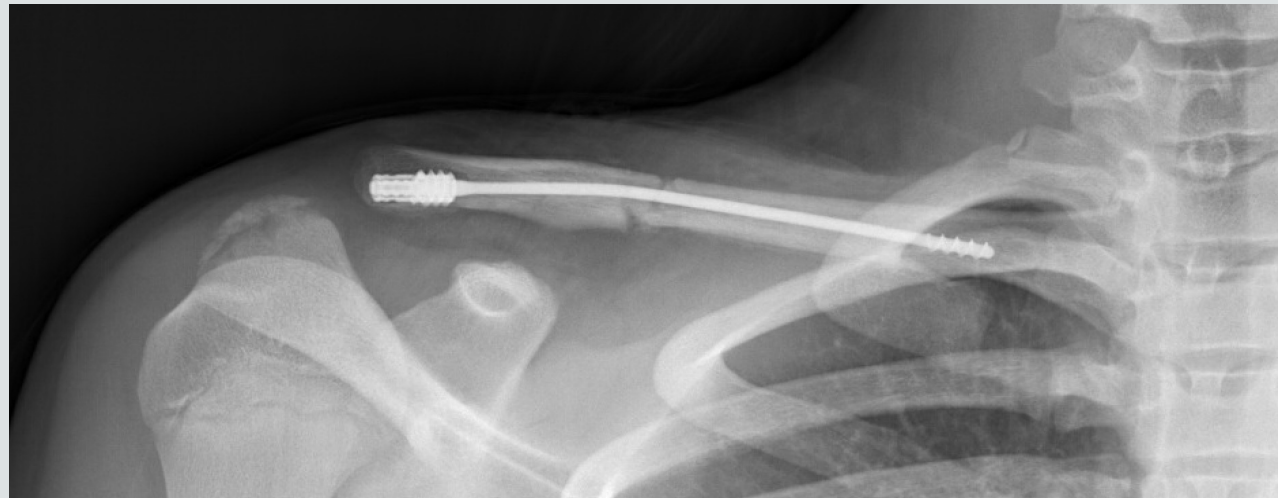

EXAMPLE
COMMINUTED LARGE BUTTERFLY FRAGMENT

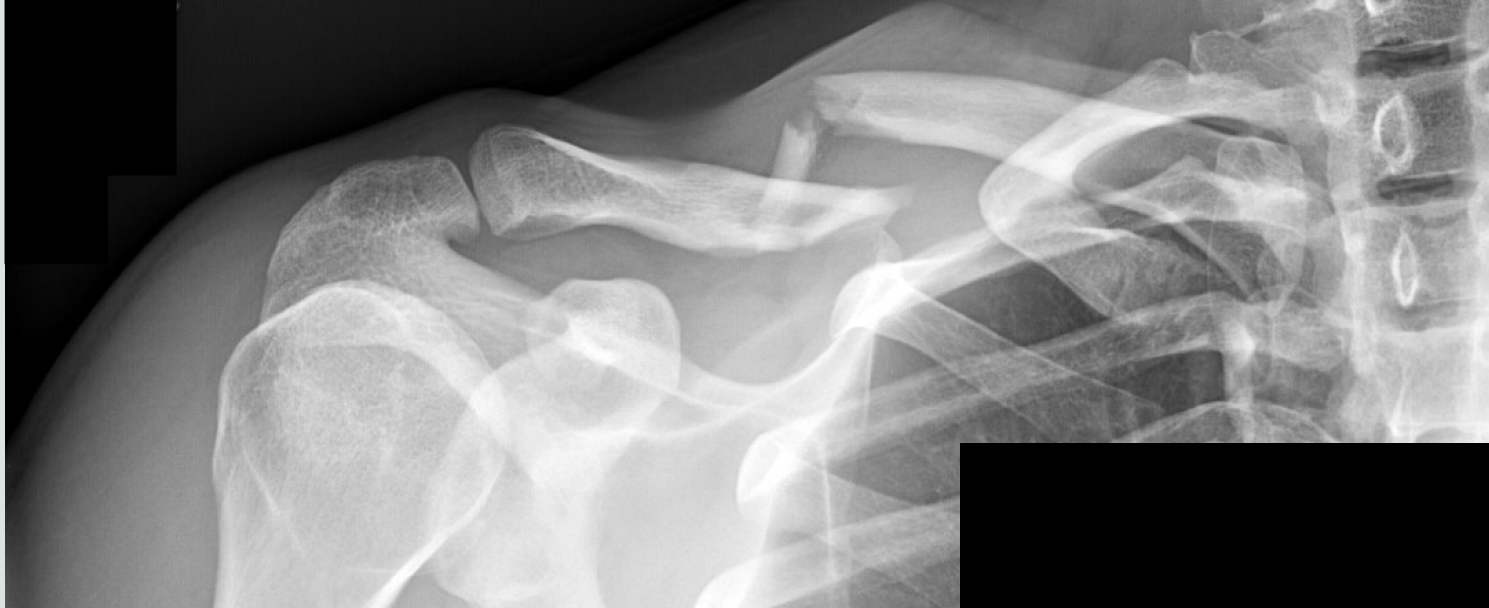

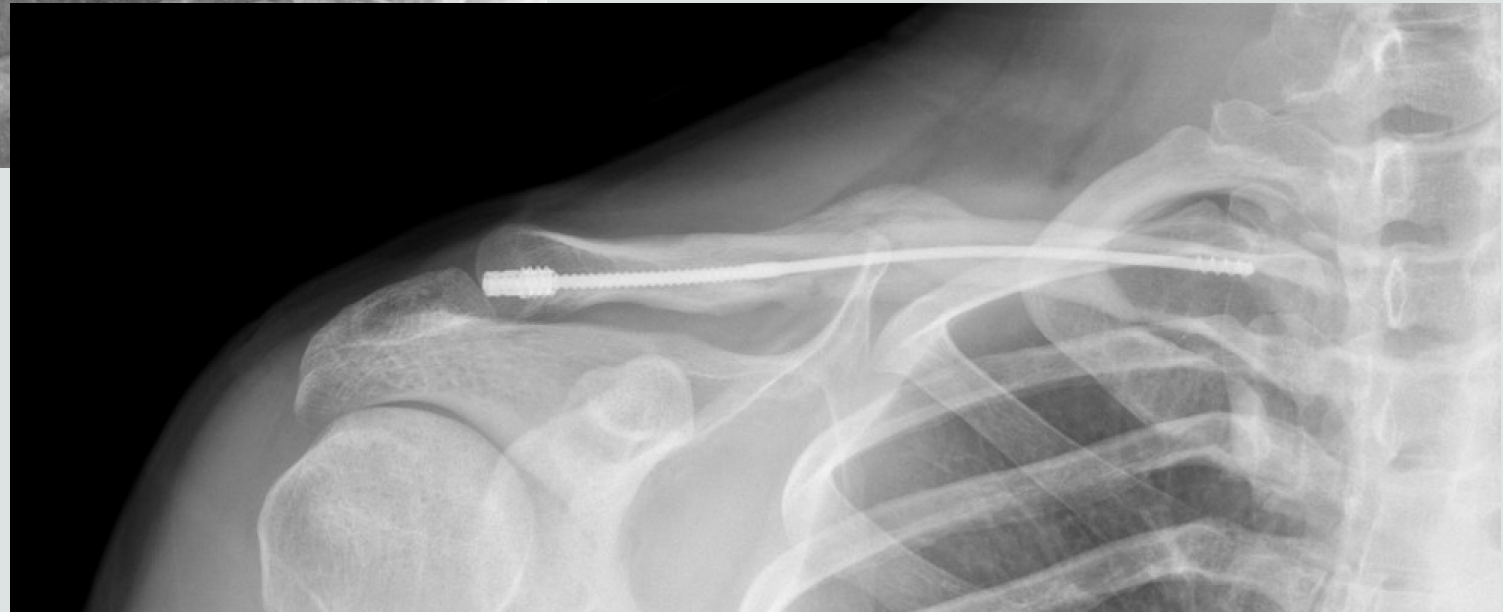

EXAMPLE

LATERAL COMMINUTED MIDSHAFT CLAVICLE FRACTURE



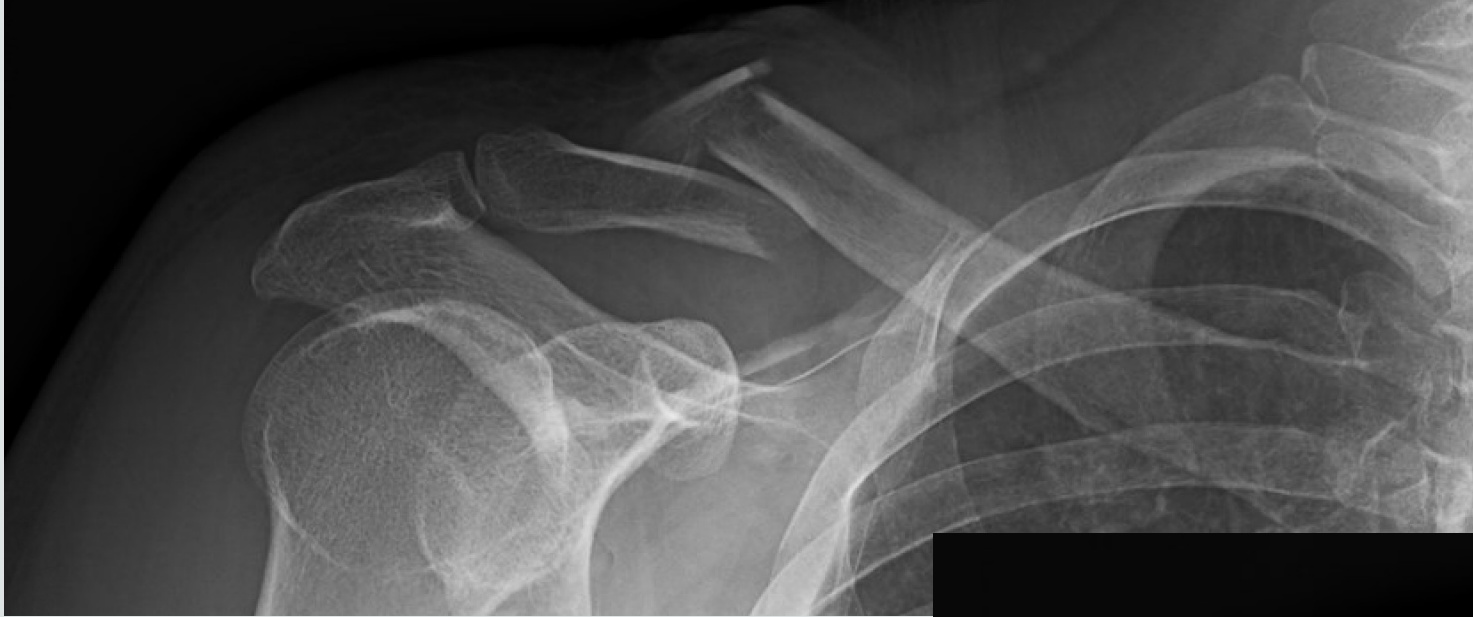

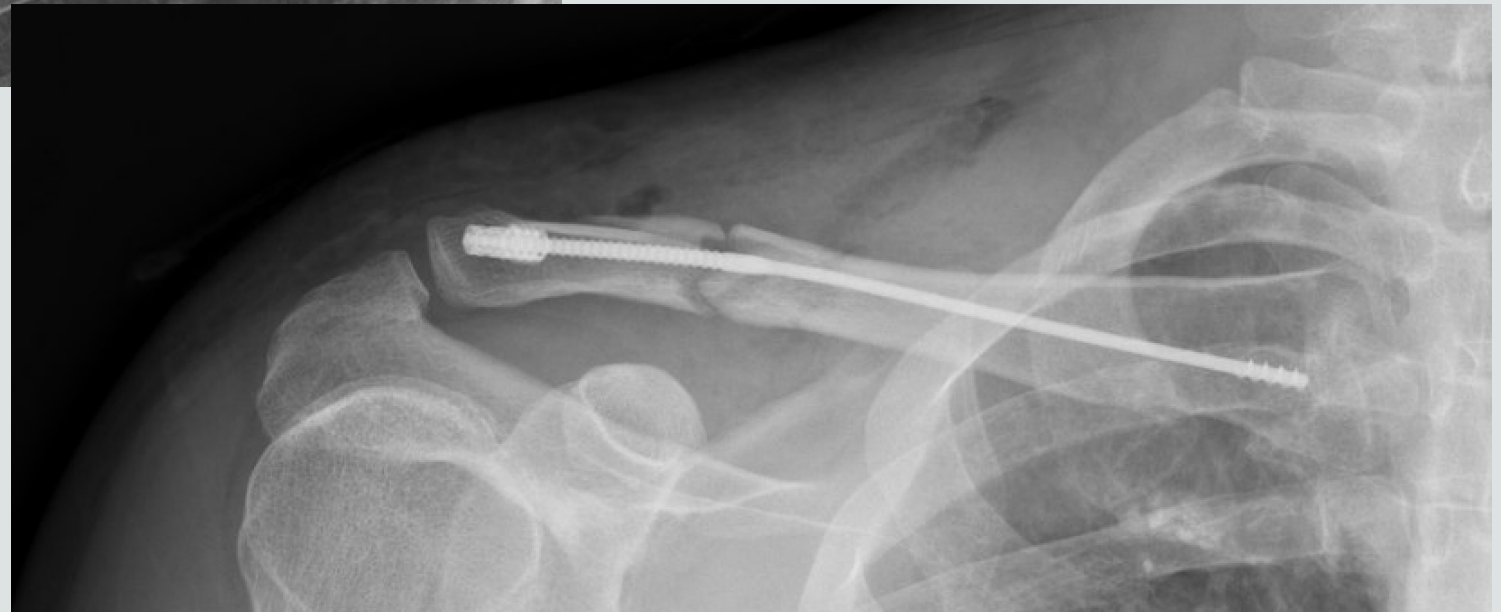

EXAMPLE SIMPLE TRANSVERSE ADOLESCENT



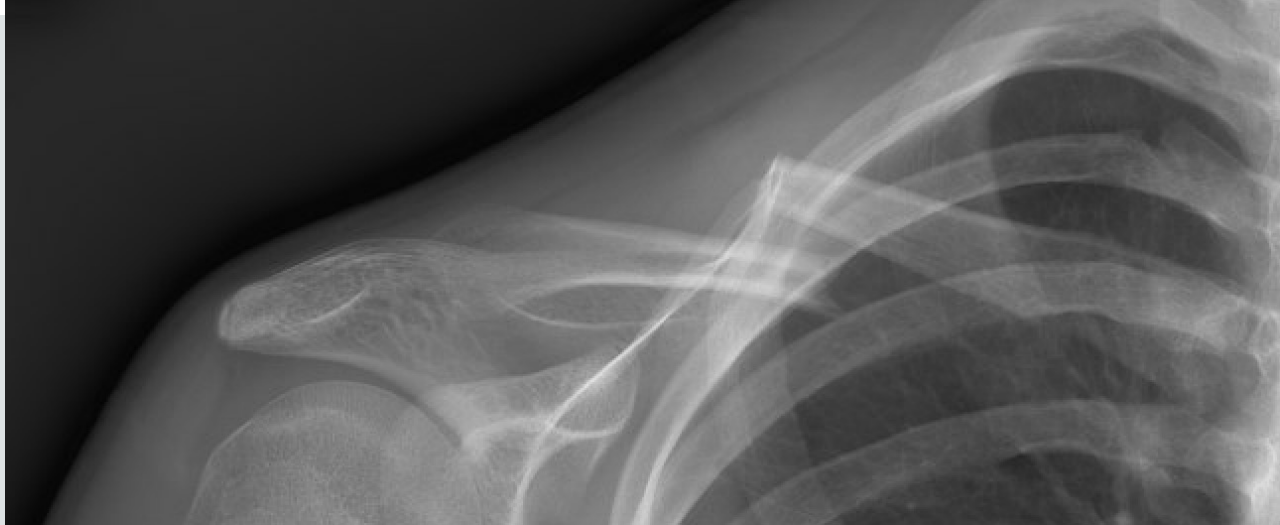

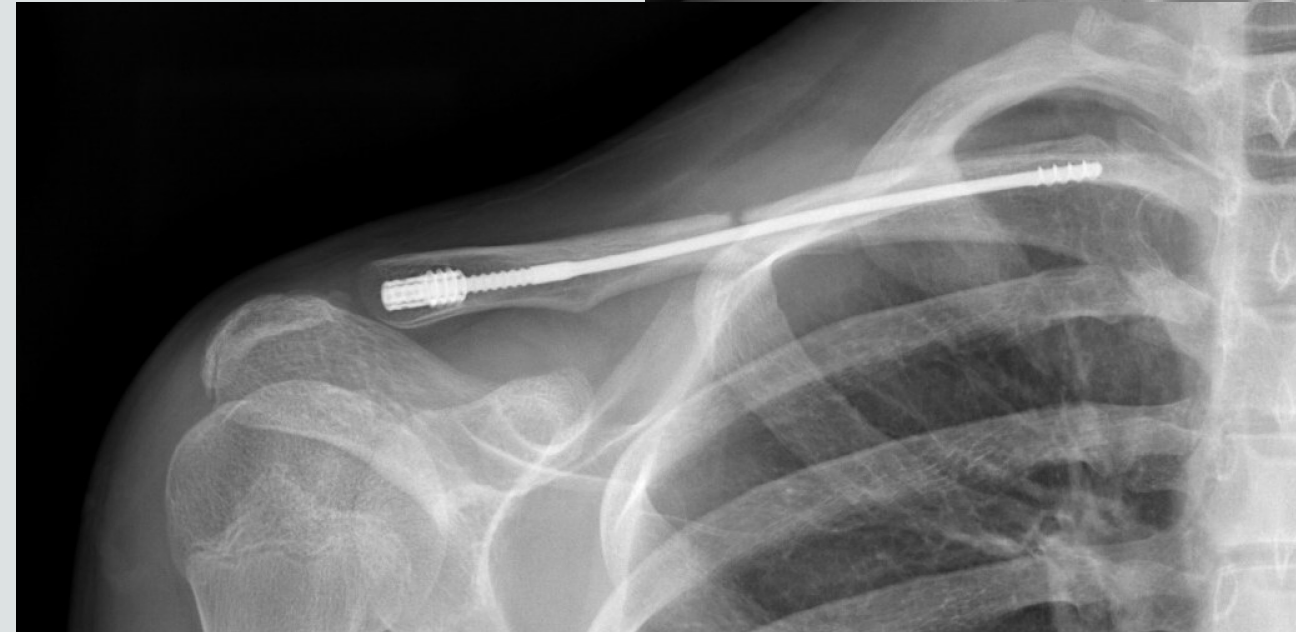

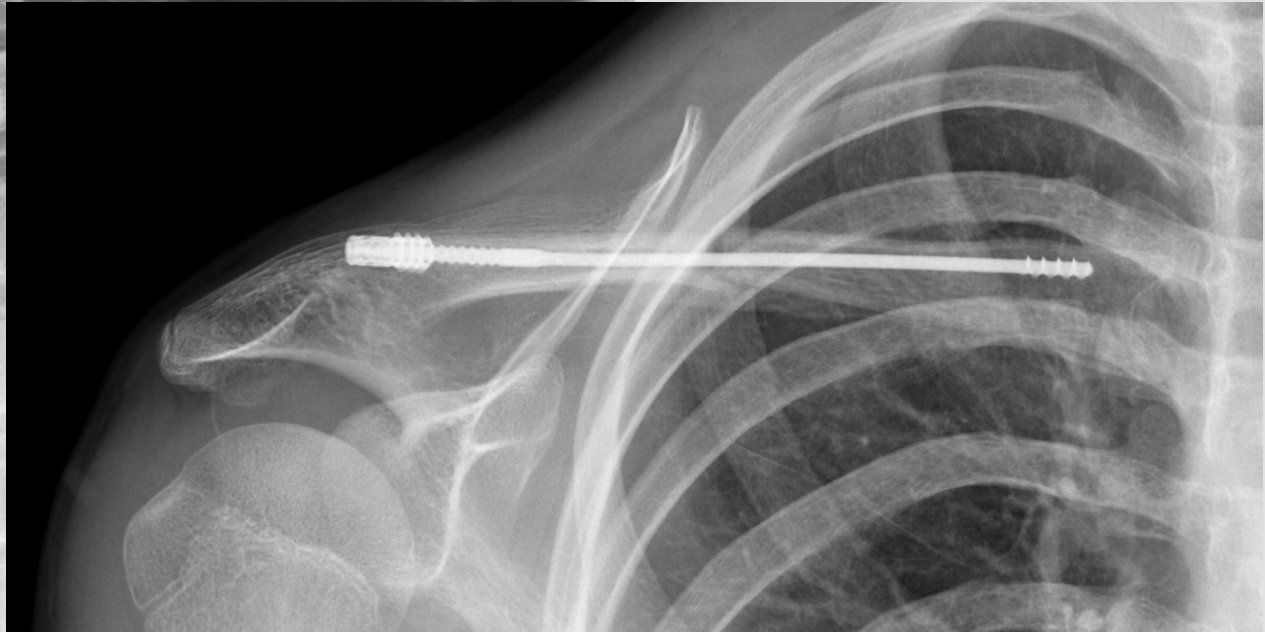

EXAMPLE
SEVERELY COMMINUTED



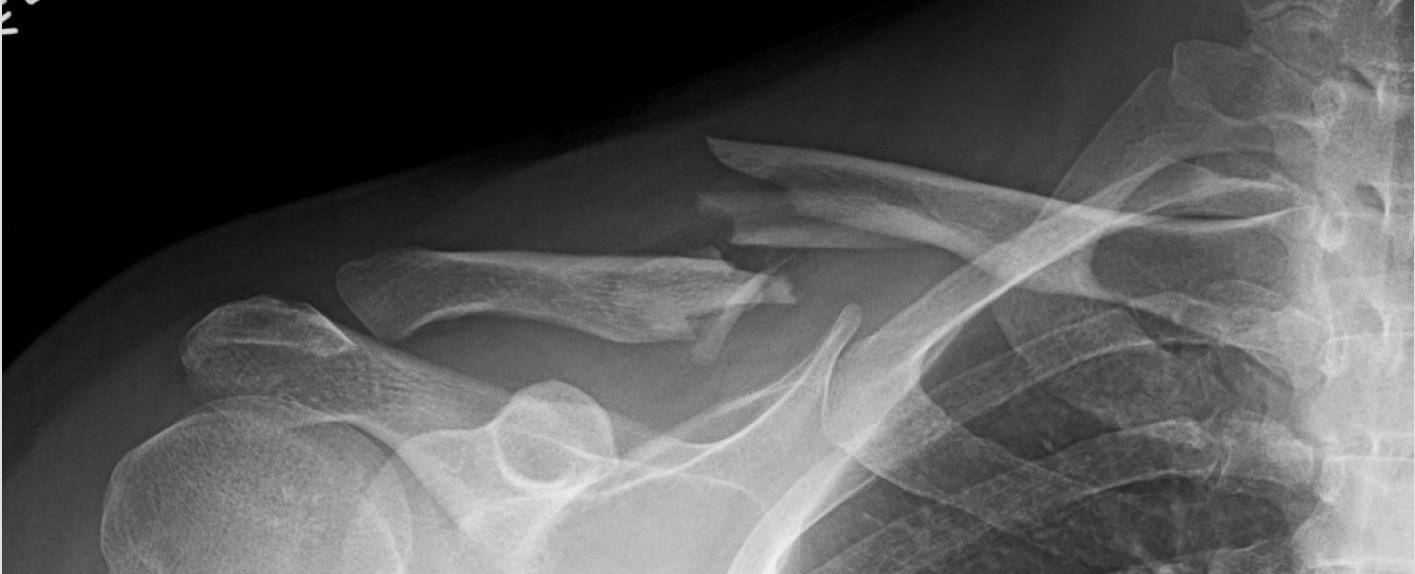

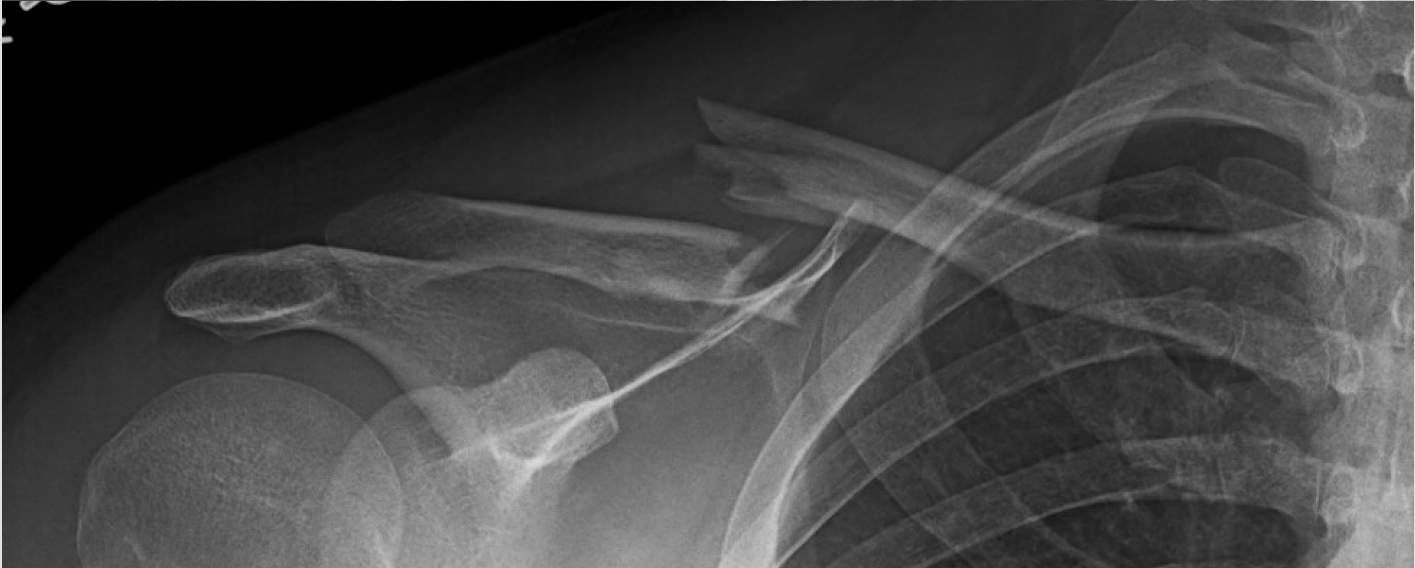

EXAMPLE
SEVERELY COMMINUTED



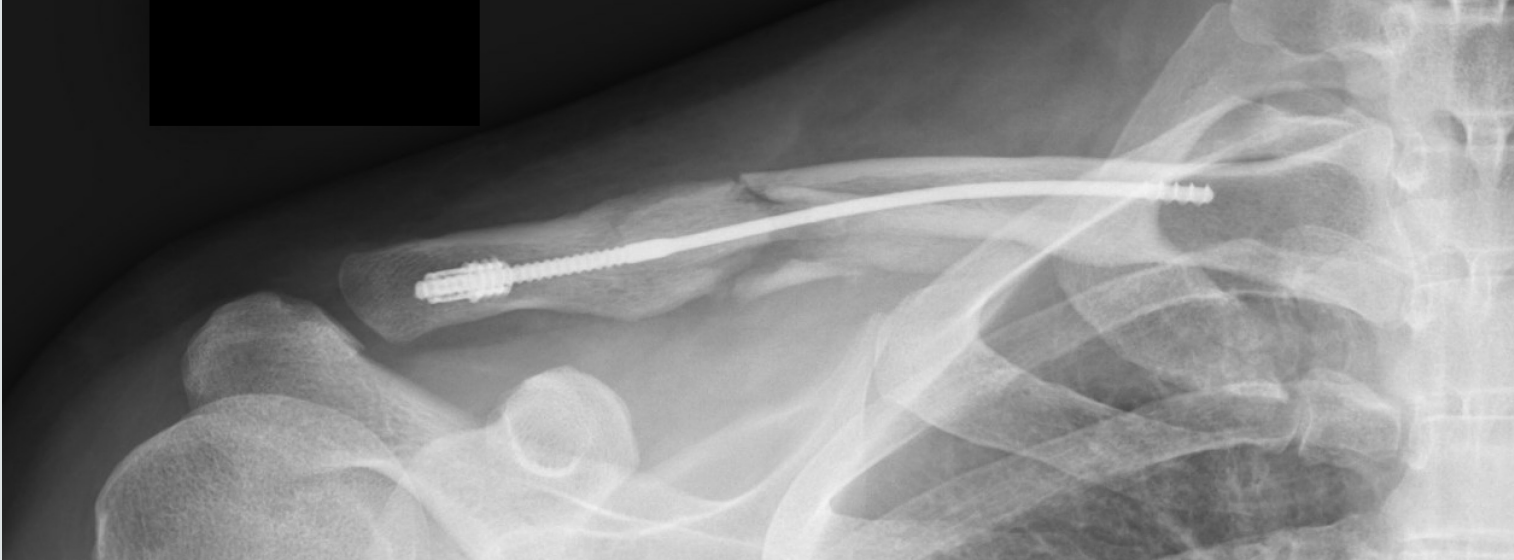

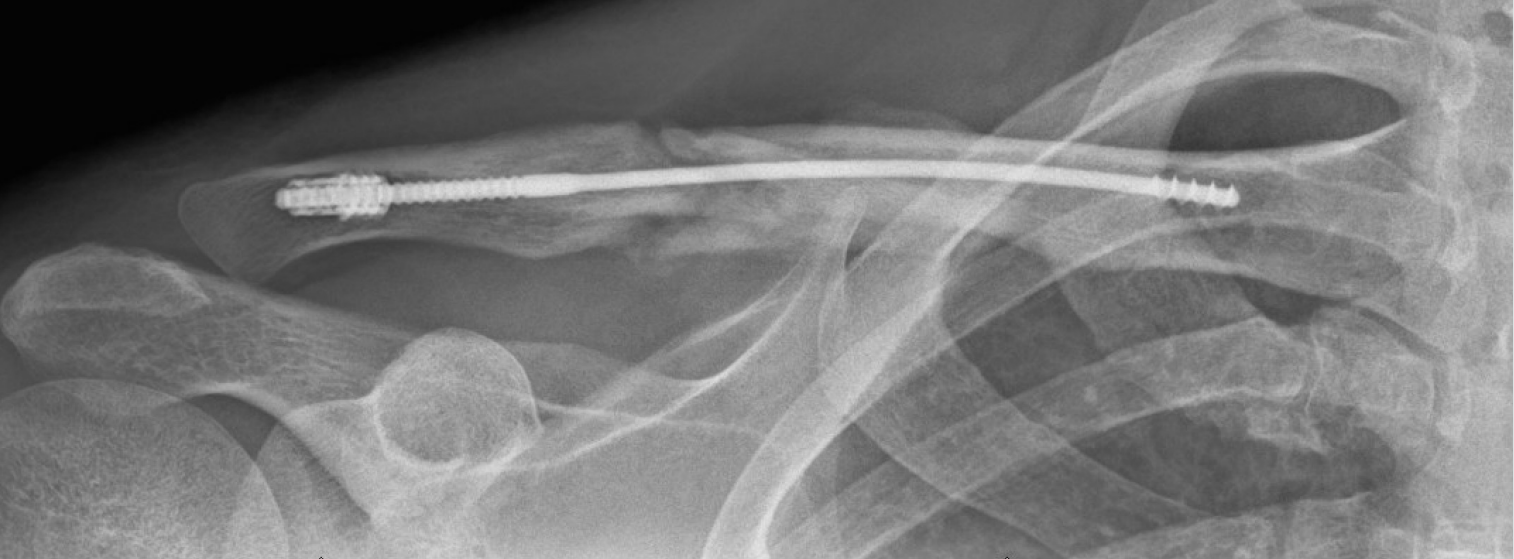

EXAMPLE
COMMINUTED Z-TYPE

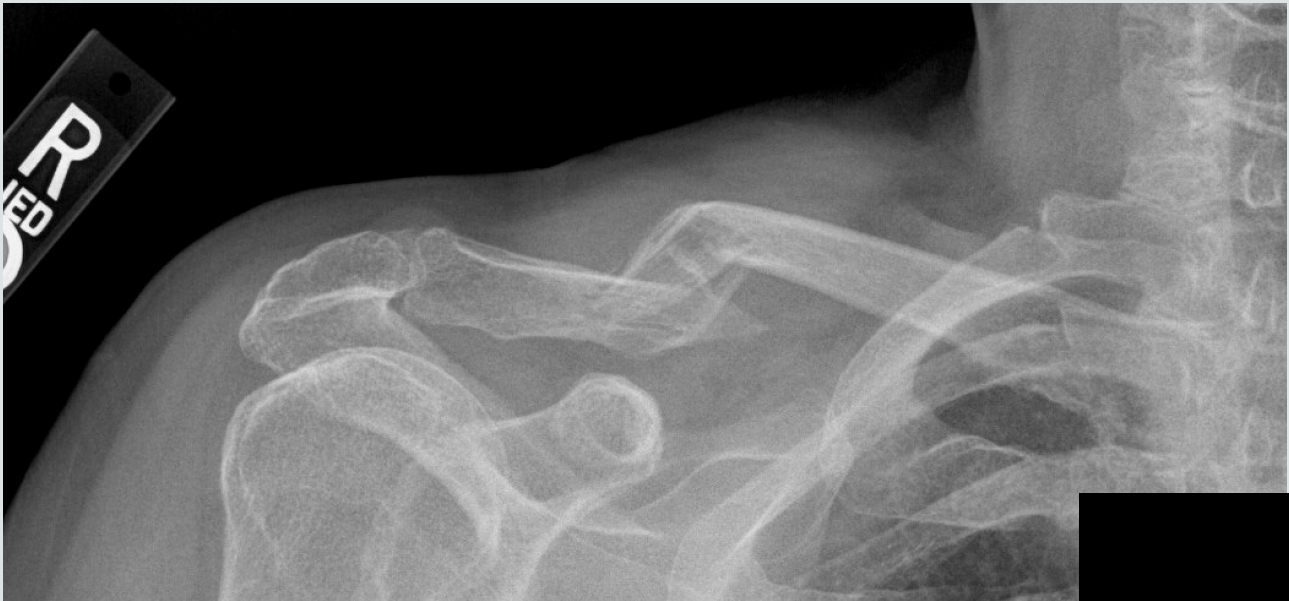

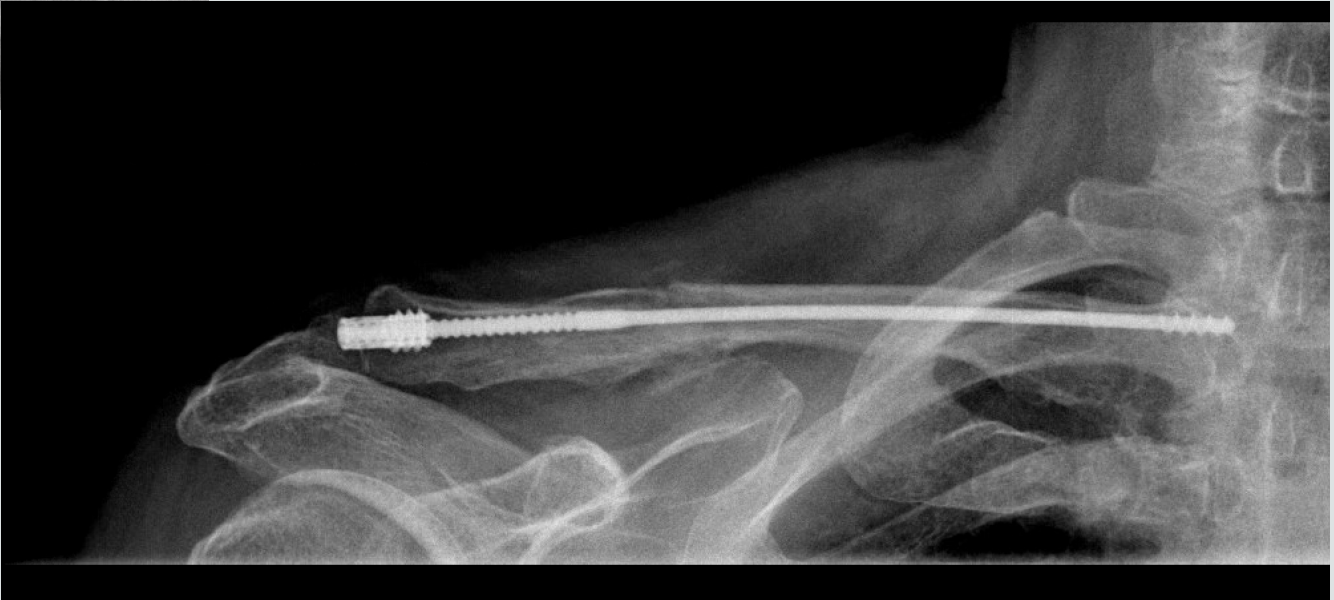

EXAMPLE

SHORT OBLIQUE SMALL BUTTERFLY FRAGMENT



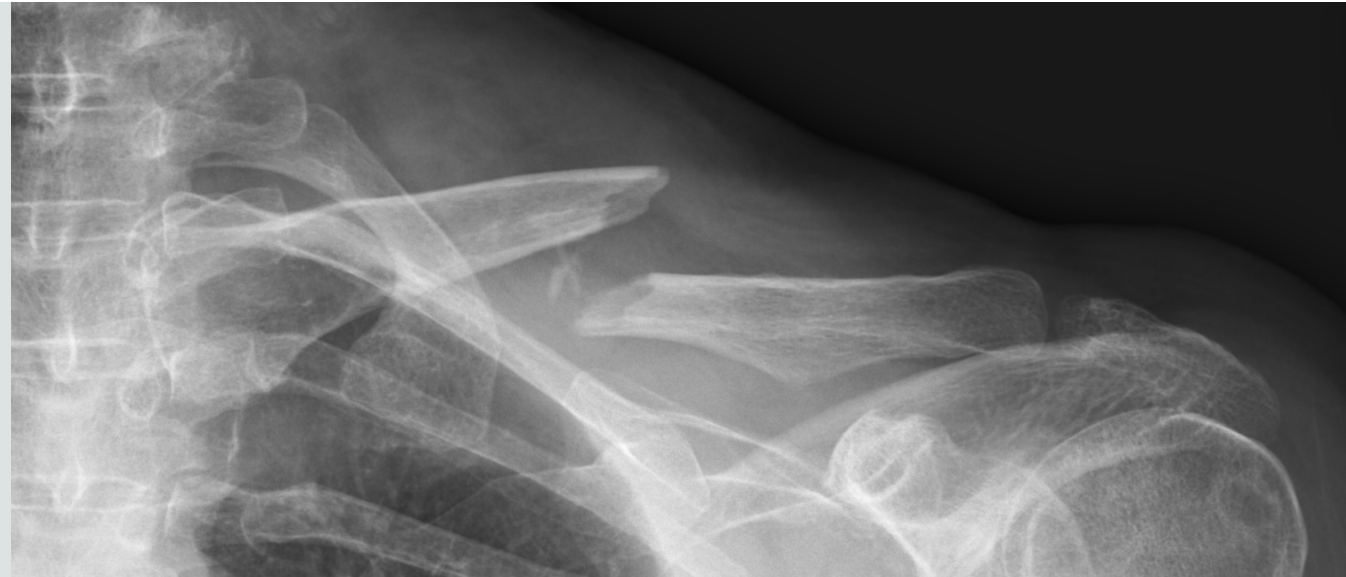

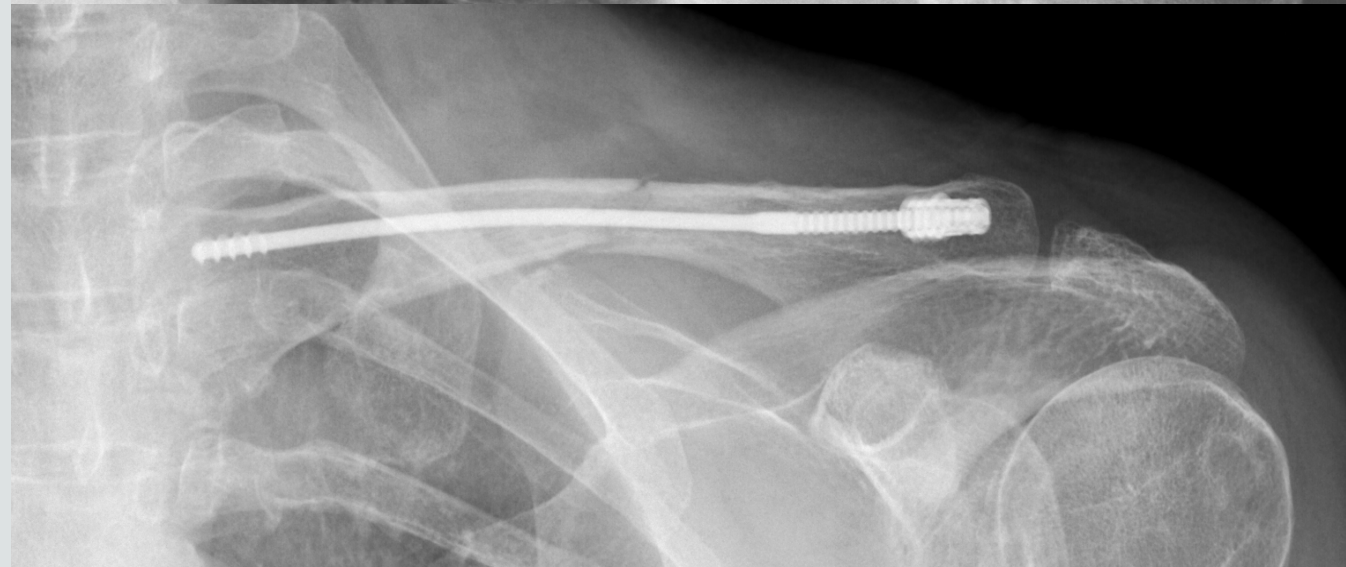

EXAMPLE
COMMINUTED

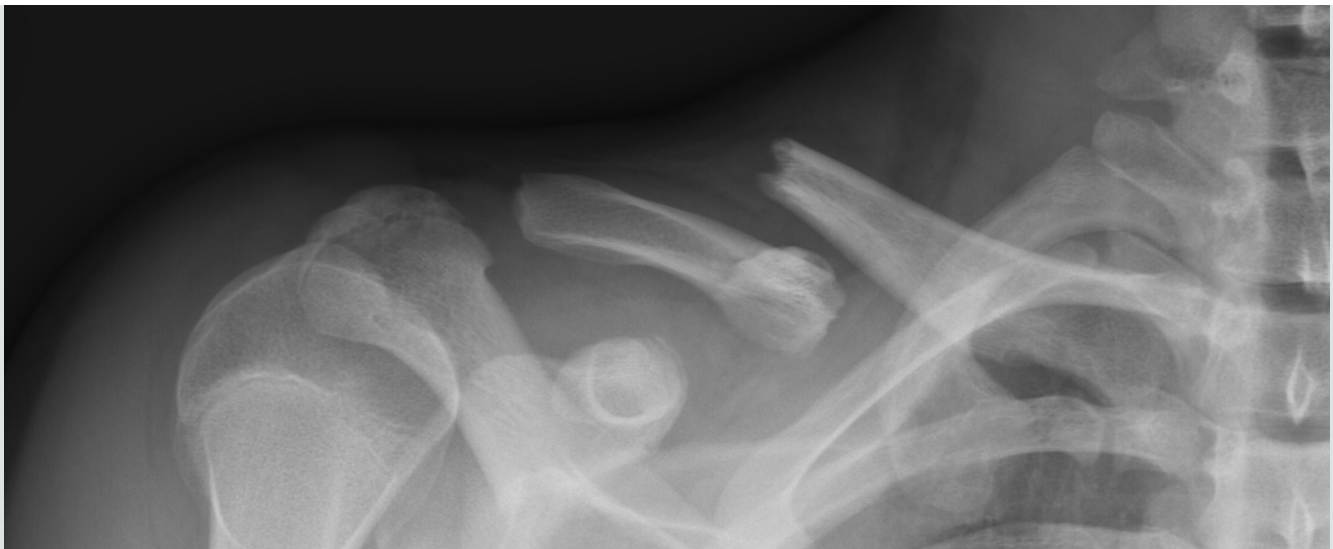

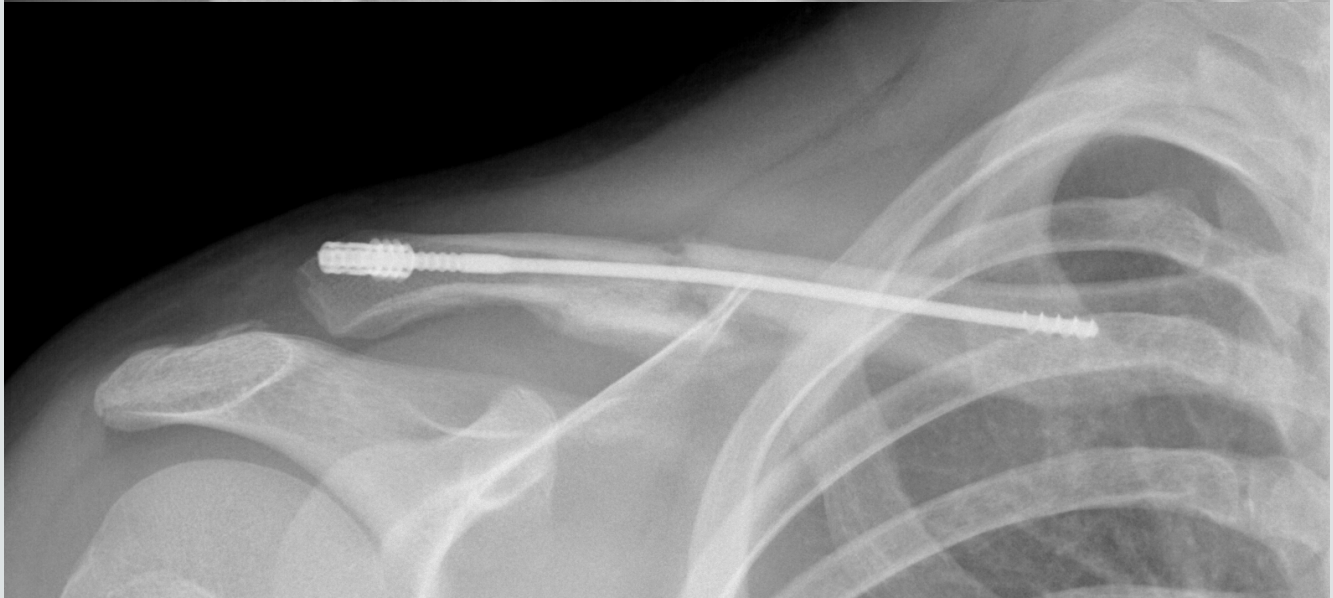

EXAMPLE
COMMINUTED

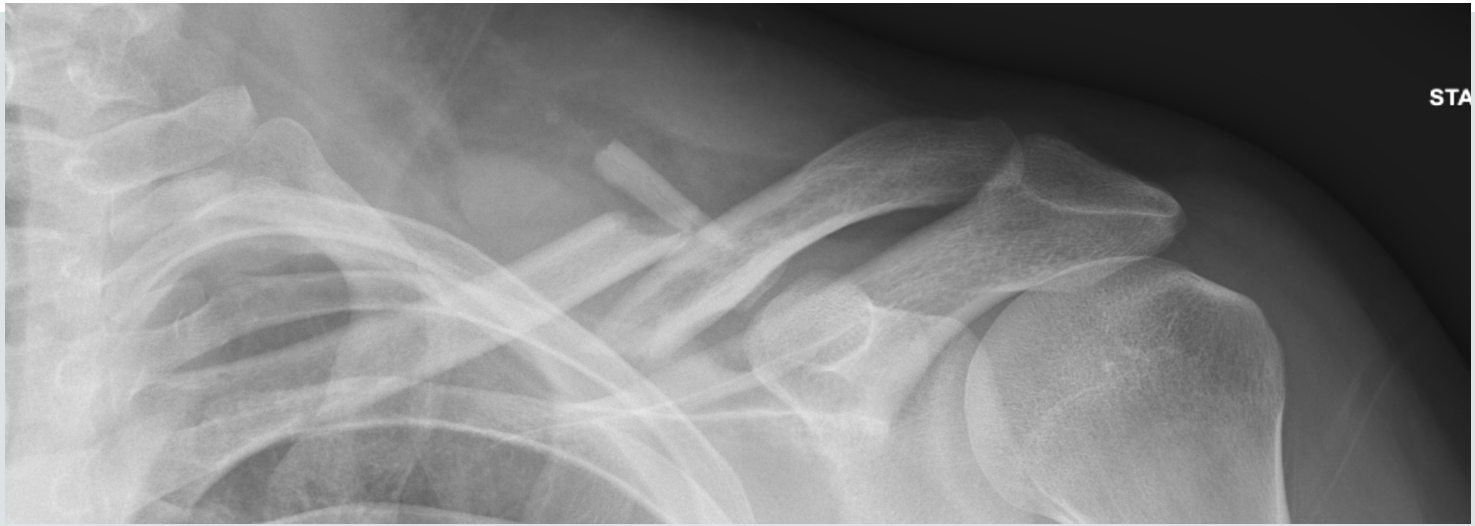

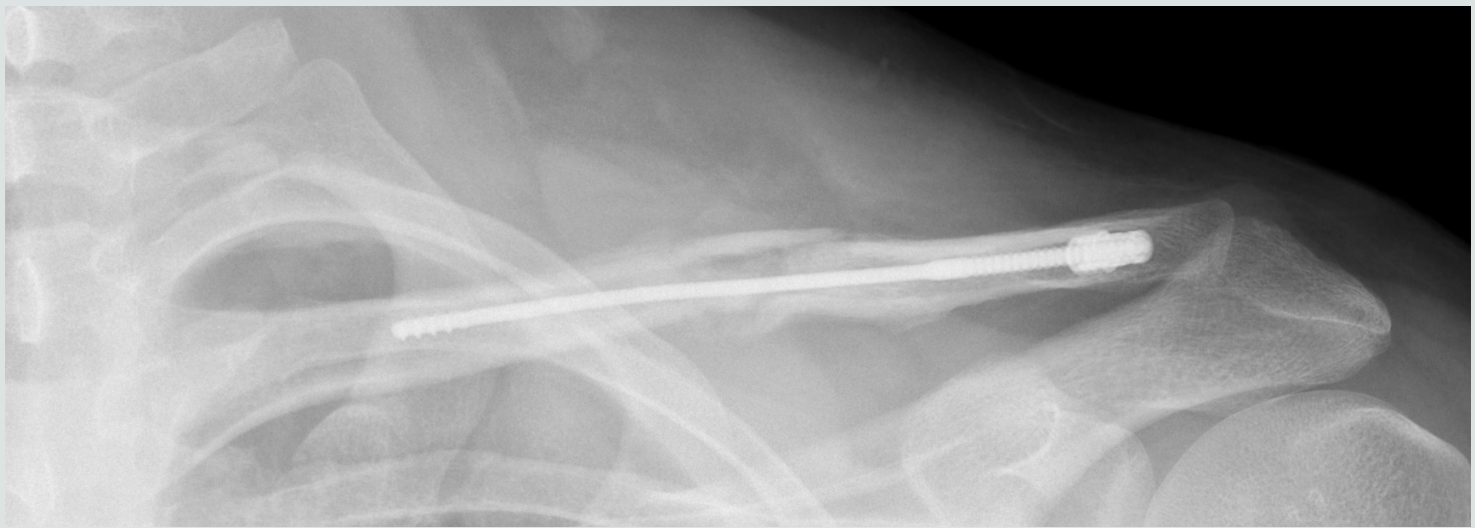

EXAMPLE

TRANSVERSE WITH LARGE BUTTERFLY FRAGMENT





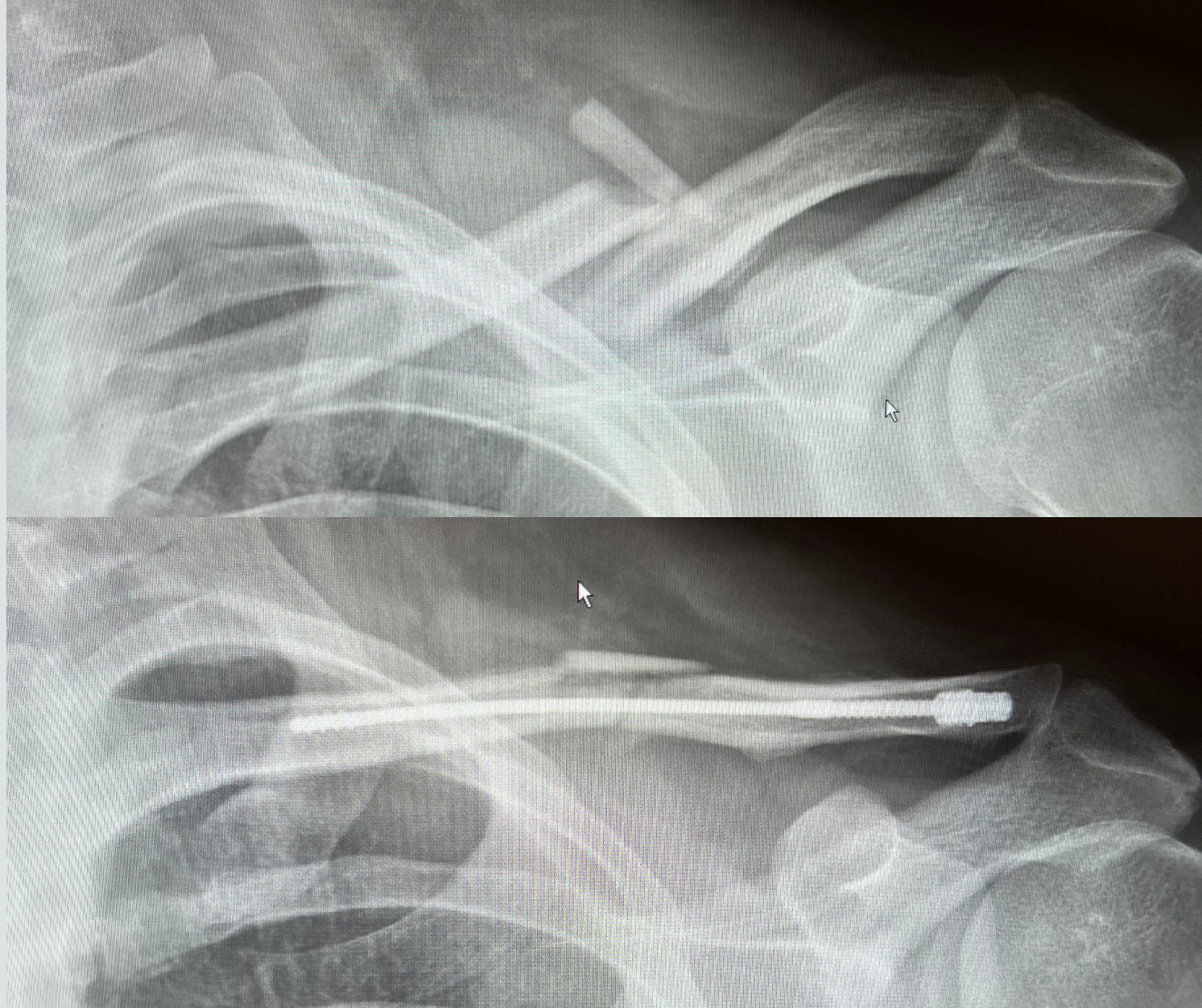

EXAMPLE INTRAOPERATIVE IMAGES



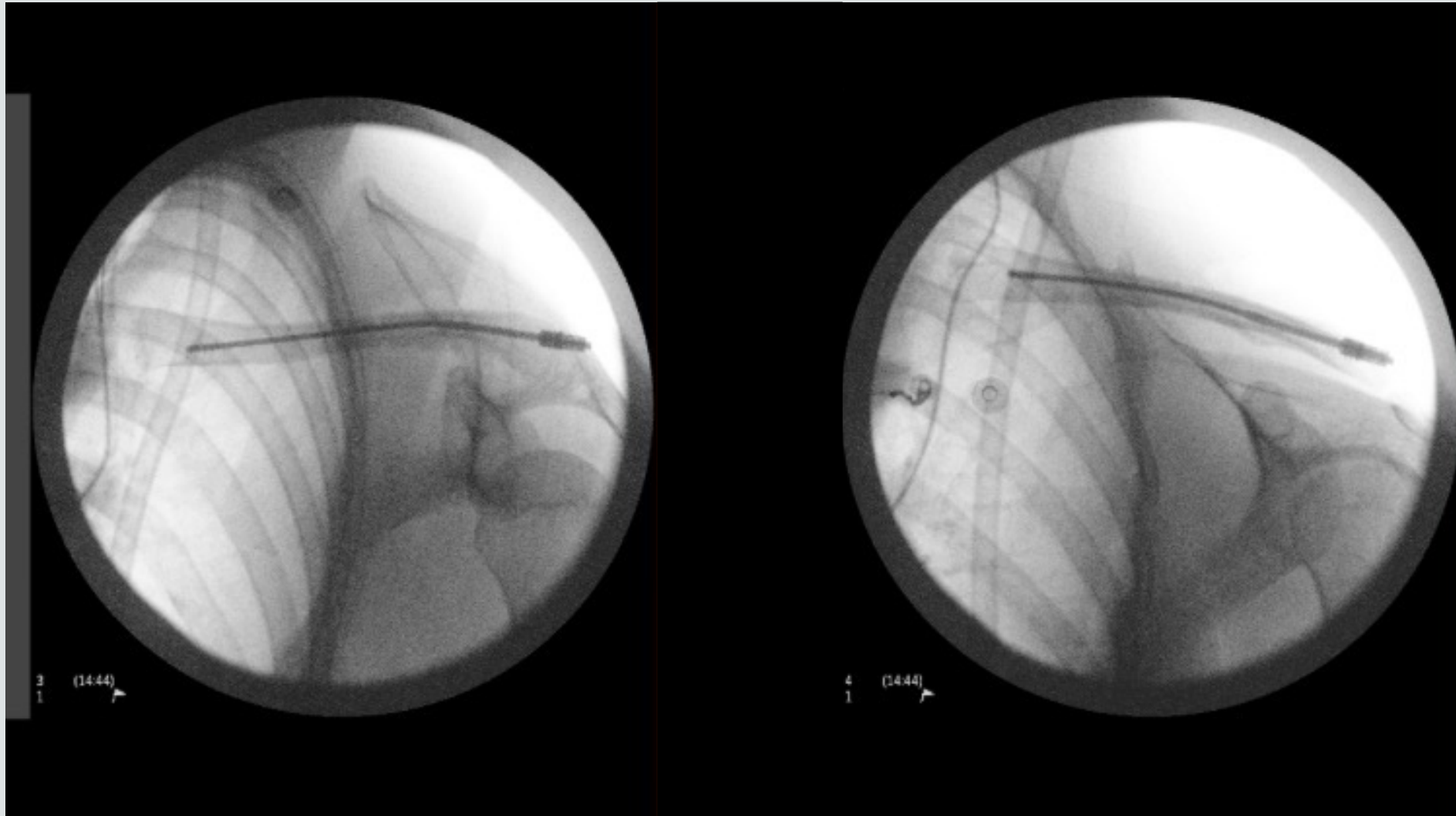

EXAMPLE INTRAOPERATIVE IMAGE



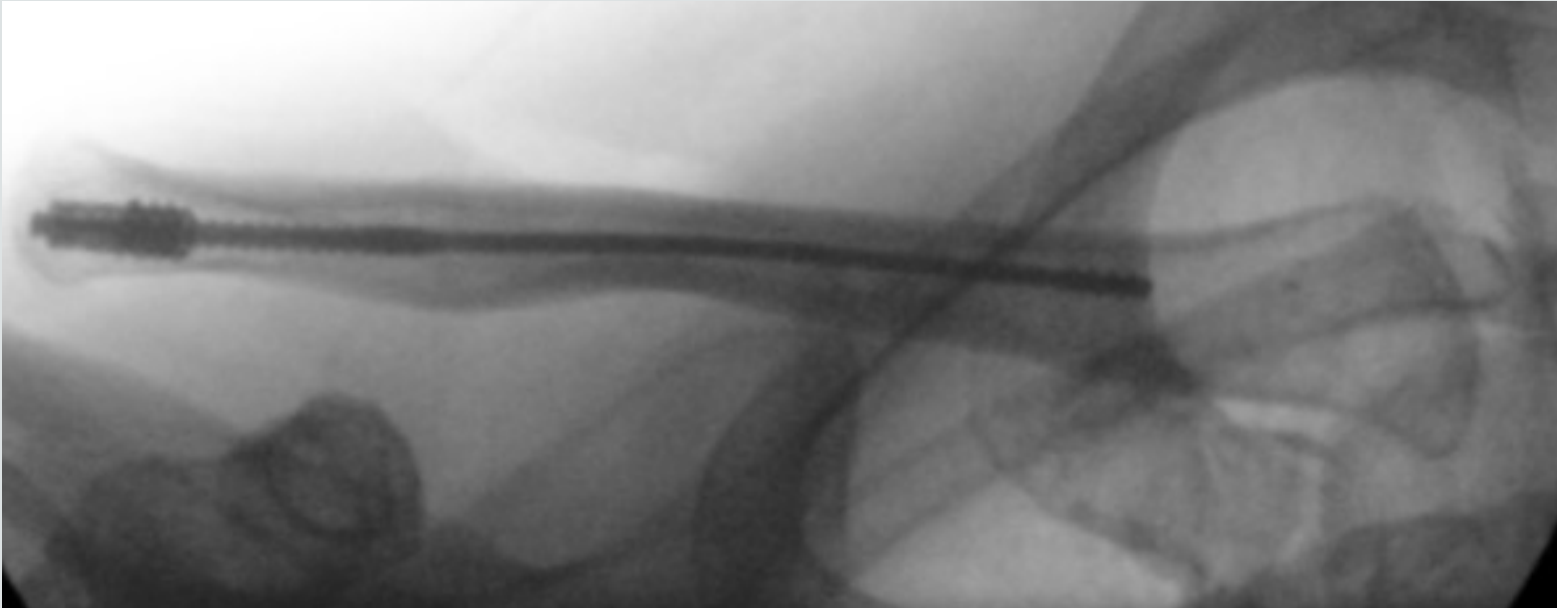

EXAMPLES FRACTURE PATTERNS

